

Flexible Nasendoscopy Report

Date: 2024-02-16-14:22

Name: Diania Prince

DOB: None

NHS-No: 0004

Fne-No: 17

Naso		
52FC8F76-D6EF-4D78-88EE-003E16DCD554.jpg		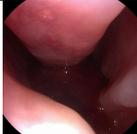 Result:normal Confidence: 99.934%
EA06F6D7-03E2-4569-884E-95567700AFBF.jpg		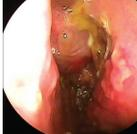 Result:abnormal Confidence: 100.000%
BD3D345F-3BD3-42F0-A645-EEE088FA5773.jpg		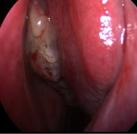 Result:abnormal Confidence: 100.000%
Nasopharynx		
5477B026-CFCE-4FDD-BF95-866E54A8F3C4.jpg		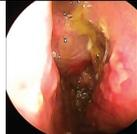 Result:abnormal Confidence: 100.000%
E79F4500-A4BB-4036-A0FD-BE92FED74CE5.jpg		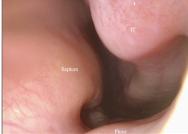 Result:normal Confidence: 100.000%
3F942702-33E8-4F89-ADE0-5C3301663B56.jpg		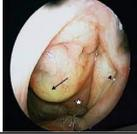 Result:abnormal Confidence: 99.971%

79EDB251-15E8-4DB4-8A8C -31848157BD27.jpg		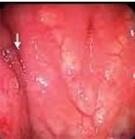 Result:abnormal Confidence: 90.435%
Vocal Cord		
9F68E18A-E45C-4445-8BAC -71CECA6AA4F8.jpg		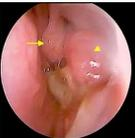 Result:abnormal Confidence: 99.978%
AA2FC19A-3B2C-4055-B2A3 -C0A877D0A4E3.jpg		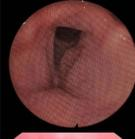 Result:abnormal Confidence: 100.000%
3DB39165-FD98-4572-BA47- C731B8A49ACD.jpg		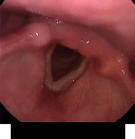 Result:abnormal Confidence: 100.000%
82E20CDB-62DB-4C2E-9918 -59D4D6071FD3.jpg		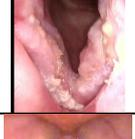 Result:abnormal Confidence: 100.000%
6ECF24CC-17BC-4E49-B066 -934596CB6CC6.jpg		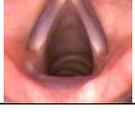 Result:abnormal Confidence: 100.000%